# GLOBAL JOURNAL OF BIO-SCIENCE AND BIOTECHNOLOGY

© 2004 - 2017 Society For Science and Nature (SFSN). All rights reserved

www.scienceandnature.org

Case Study

## INCIDENCE OF COLIBACILLOSIS IN KINGFISHER BIRD

S. S. Naik<sup>\*</sup>, S. Sathapathy<sup>1</sup>, R. Mahapatra<sup>2</sup> and K.C. Dehury<sup>3</sup>

\*Department of Veterinary Microbiology, <sup>1</sup>Department of Anatomy and Histology, <sup>2</sup>Department of Veterinary Pharmacology and Toxicology, <sup>3</sup>Department of ARGO, C.V.Sc. & A.H., OUAT, Bhubaneswar – 751 003

\*Corresponding author email: drsangramsinghnaik@gmail.com

## ABSTRACT

A common Kingfisher bird (*Alcedo atthis*) was presented with clinical signs of respiratory distress, depression, weakness, yellowish diarrhoea, vent pasted with faeces and died suddenly. After death, the post-mortem findings lay the first foundation of *E. coli* infection which was later confirmed by bacteriological and biochemical tests. The antibiotic sensitivity test revealed results that were specific for the bird under study.

KEY WORDS: Incidence, Colibacillosis, Kingfisher bird.

## INTRODUCTION

Escherichia coli is a rod-shaped, Gram-negative, facultative anaerobic bacterium that belongs to the Enterobacteriaceae family. E. coli typically colonizes the intestinal tract of humans (Drasar and Hill, 1974), mammals and birds (Sokja, 1965). E. coli strains are usually found confined to the intestinal lumen, however in imunosuppressed hosts or when the gastrointestinal barriers are violated, these bacteria may cause infectious diseases (Nataro and Kaper, 1998). Besides that, there are E. coli strains originated from adapted pathogenic clones that cause diseases among healthy animals (Nataro and Kaper, 1998). Pathogenic E. coli are associated with intestinal (Nataro and Kaper 1998) and extraintestinal human infections, like cystitis and pyelonephritis (Pechere, 1985), septicemia (Orskov and Orskov, 1985) and meningitis in neonatal infants (Overall Jr, 1970). Among other animals, pathogenic E. coli strains are also able to cause extraintestinal infections such as urinary infection (Wooley and Blue, 1976, Peeters, 1994) and pyometra (Bjurstrom, 1993) in dogs, and respiratory diseases in birds (Kaper et al., 2004). Currently, E. coli is considered to be the most significant example of gramnegative bacterium related with diverse diseases because of the different pathogenicity mechanisms and diseases that it is able to cause. Avian pathogenic E. coli strains are known as APEC (Dho-Moulin and Fairbrother, 1999) and associated with diverse diseases, mainly are extraintestinal, being responsible for great losses in the avian industry (Gross, 1994). Colibacillosis was rporetd by many researchers in different countries(omer et al.,2008, Vandekrchoveet al.,2004; Yang et al, 2004, Saenz et al.,2003, White et al.,2000) . therefor the diseas is considred one of the principal causes of mortality and morbidity in birds. Inflammation of the oviduct causes in decreased egg production and sporadic mortality in laying chickens and breeders, salpingitis that occurs when E. coli ascends the oviduct from the cloaca and extension into the

body cavity through the compromised oviduct wall that leads to concurrent peritonitis (Barnes *et al.*, 2003).

## History and Clinical signs

A common Kingfisher was presented with clinical signs of respiratory distress, depression, weakness, yellowish diarrhoea, vent pasted with faeces and died suddenly.

## **Post-mortem findings**

After death the post-mortem examination was conducted. Necropsy revealed characteristic lesions in the liver, intestine, and gall bladder. The liver was enlarged, pale, friable and necrotic (Fig. 1). The gall bladder was distended with bile and haemorrhages were seen in the intestine (Fig. 2) (Omer *et al.*, 2010). Also pericarditis was recorded as one of the prominent lesions (Fig. 1).

## Isolation and identification of bacteria

After conducting necropsy, a small part of affected intestine was processed for bacteriological examination. The collected Sample was inoculated on Nutrient Broth and incubated at 37°C for 24 hours and then transferred on selective media (Mac Conkey agar and Eosin methylene blue agar). The colonies were examined with naked eye for their cultural characteristics, morphological properties and any changes in the media. Gram-stained slides were obtained which were examined microscopically. The intestinal culture yielded round colonies with typical metallic sheen in Eosin methylene blue (EMB) agar (Fig. 4) (Horvath and Ropp, 1974). The colonies on MacConkey lactos agar appeared small, round and pink coloured (Fig. 3) (March and Ratnam, 1986). Gram stained smear showed uniform gram negative bacilli.

## **Biochemical tests of the isolate**

The isolate was identified by using standard biochemical test kit (KB001 TM HiIMViC, India) (Fig. 5) including, indol, methyl red, voges praoskauers, citrate utilisation and carbohydrate fermentation test (glucose, Adonitol, arabinose, lactose, sorbitol, manitol, Rhamnose and sucrose). The isolate was biochemically identified as

#### Colibacillosis in Kingfisher bird

E.coli using standard biochemical test kit (Omer et al.,

2010).

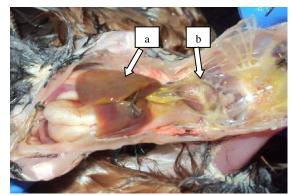

**FIGURE 1:** Figure showing lesions in a) liver and b) heart of a kingfisher bird affected with Colibacillosis

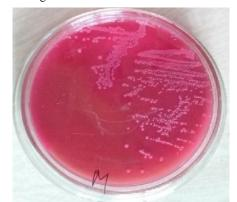

FIGURE 3: Figure showing pink colonies of E.coli on Mac conkey lactose Agar

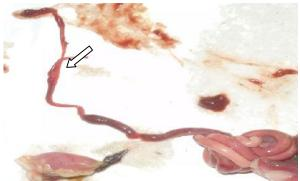

FIGURE 2: Figure showing haemmorrhagic lesions (arrow) in the intestine of a kingfisher bird affected with Colibacillosis

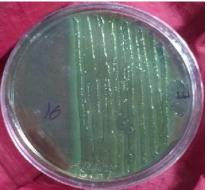

**FIGURE 4:** Figure showing metallic sheen appearance of *E. coli* colonies on Eosin Methylene Blue Agar



FIGURE 5: KB001 TM HiIMViC, India Biochemical test Kit

### Antimicrobial susceptibility test

According to the standard operational procedures, antimicrobial susceptibility tests were done against 14 antimicrobial drugs on Mueller-Hilton agar (Oxoid, Hampshire, England) using Kirby Bauer disk diffusion method (Fig. 6 and Fig. 7). The antimicrobial agents tested were: Tetracycline (30  $\mu$ g), Nitrofurantoin (300  $\mu$ g), Erythromycin (15 $\mu$ g), Chloramphenicol (30 $\mu$ g), Gentamicin (10 $\mu$ g), Co-Trimoxazole (25 $\mu$ g), Ceftriaxone (30 $\mu$ g), Norflaxocin (10 $\mu$ g), Amoxicillin- Clavulinic acid (20/10 $\mu$ g), Nalidixic acid (30 $\mu$ g), Ampicilin-cloxacilin



FIGURE 6 and 7. Zone of inhibition on Mueller Hilton Agar using Kirby Bauer disk diffusion method

( $10\mu g$ ), Cefuroxime ( $30\mu g$ ), Ceftriaxone ( $30\mu g$ ), Piperaciline-Tazobactam ( $100\mu g$ ), Ampicilin ( $10\mu g$ ). Resistance data were interpreted according to National Committee for Clinical laboratory Standards (NCCLS) (Table 1). The isolate was sensitive to Gentamicine, Norfloxacin, Nitrofurantoin, howeverit was intermediately sensitive to Chloramphenicol and Co-Trimoxazole. It was completely resistant to Tetracycline, Erytromycin, Amoxicilin-Clavulinic acid, Nalidixic Acid, Ampicilin-Cloxacilin, Cefuroxime, Ceftriaxone, Piperacilin-Tazobactam and Ampicilin.

S1.	Name of the anti-	Zone of	Sensitivity
No.	microbials	inhibition (mm)	~~~~~ <u>,</u>
1	Gentamicine	15	Senitive
2	Norfloxacin	22	Sensitive
3	Nitrofurantoin	19	Sensitive
4	Cotrimoxazole	13	Moderately sensitive
5	Chloramphenicol	17	Moderately sensitive
6	Tetracycline	0	Resistant
7	Erythromycin	0	Resistant
8	Amoxyclav	0	Resistant
9	Nalidixic acid	0	Resistant
10	Ampicilin+cloxaciin	7	Resistant
11	Cefuroxim	0	Resistant
12	Ceftriaxone	0	Resistant
13	Piperacilin+tazobactam	8	Resistant
14	Ampicilin	0	Resistant

TABLE 1:	Antimicrobial	sensitivity	profile of E.col	i isolate

#### CONCLUSION

It is apparent that APEC causes multi-factorial diseases, which involves host-pathogens interactions. The results of this study show high rates of antimicrobial resistance to Tetracycline, Erytromycin, Amoxycilin-Clavulinicacid, Nalidixic Acid, Ampicilin- Cloxacilin, Cefuroxime, Ceftriaxone, Piperacilin-Tazobactam and Ampicilin. Nitrofurantoin, Norfloxacin and Gentamicin are considered appropriate for empirical treatment of *E. coli*. Further, molecular and biological characterization linked to appropriated animal models is needed to better understand the APEC pathogenesis. The incidence of colibacillosis in common Kingfisher bird is successfully reported here.

#### REFERENCES

Barnes H.J, Vaillancourt J.P. & Gross W.B. (2003) Newcastle disease, p.631-656. In: Ibid. (Ed.), Diseases of Poultry. 11<sup>th</sup> ed. Iowa State University Press, Ames.

Bjurstrom, L. (1993) Aerobic bacteria occurring in the vagina of bitches with reproductive disorders. *Acta Vet. Scand.* **34**:29-34.

Dho-Moulin, M. & Fairbrother, J.M. (1999) Avian pathogenic *Escherichia coli* (APEC). *Vet. Res.* **30**:299-316.

Drasar, B.S. & Hill, M.J. (1974) Human Intestinal Flora. Academic Press, London, UK, pp.36-43.

Ewers, C., Janseen, T. and Wieler, L.H. (2003) Avian pathogenic *E. coli* (APEC). *Berl. Munch. Tierarztl. Wochenschr*, **116**: 381-394.

Gross, W.B. (1994) Diseases due to *Escherichia coli* in poultry, pp.237-259. In: Gyles C.L. (Ed.), *Escherichia coli* in Domestic Animals and Humans. CAB International, Wallingford, UK.

Kaper, J.B., Nataro, J.P. & Mobley, H.L. (2004) Pathogenic *Escherichia coli. Nat. Rev. Microbiol.* **2**:123-140.

Nataro, J.P. & Kaper, J.B. (1998) Diarrheagenic *Escherichia* coli. Clin. Microbiol. Rev. 11:142-201.

Omer, M.M., khalda, A., Abusalab, S.M., gumaa, M.M., Mula, S.A. and Ahmed, A.M. (2008) An outbreak of Gumboroo disease associated with colibacilosis among broilrand layer chicks in Kassala state, Easter sudan. RJPS , 2:27-28.

Orskov, I. & Orskov, F. (1985) *Escherichia coli* in extraintestinal infections. J. *Hyg.* **95**:551-575.

Pechere, J.C. (1985) Facteurs microbiologiques de pathogénicité l'exemple de *E. coli*, pp.7-52. In: Khoury S. (Ed.), Urologie Pathologie Infectieuse et Parasitaire. Masson, Paris.

Hovarth, R.S. and Ropp, M.E. (1974) Mechanism of Action of Eosin-Methylene Blue Agar in the Differentiation of *Escherichia coli* and *Enterobacter Aerogenes*. International journal of systematic bacteriology, pp. 221-224.

Sandra, B. March and Samuel Ratnam (1986) Sorbitol-MacConkey Medium for Detection of Escherichia coli 0157:H7 Associated with Hemorrhagic Colitis. Journal of clinical microbiology, pp. 869-872.

Sokja, W.J. (1965) *Escherichia coli* in Domestic Animals and Poultry. Commomw. Agric. Bureaux, Farnham Royal, Bucks, England, pp.157.

Wayne, P.A. (2009) Clinical and Laboratory Standards Institute (CLSI) performance standards for antimicrobial disk diffusion susceptibility tests 19<sup>th</sup> ed. Approved standards, CLSI documents, M100-S19.

White, D.G., Piddock, L.J.V. Maurer, J.J., Zhao, S., Ricci, V. &Thayer, S.G. (2000) Charactrisation of fluroquinoone resistance among veterinary isolates of avian *Eschrichia coli*. *J.Antimicrob. Agents Chemothr.*, **44**: 2867-2899.

Yang, H., Chen, S., White, D.G., Zhao, S., McDermott, P., Walker, R. and Mng, J. (2004) Characterisation of multipleantimicrobial-resistant *Escherichia coli* isolates from diseased chickens and swine in China. J. Clin. Microbiol.. **42**: 3483-3489.