

INTERNATIONAL JOURNAL OF ADVANCED BIOLOGICAL RESEARCH

© 2004-2017 Society For Science and Nature (SFSN). All Rights Reserved.

www.scienceandnature.org

Short Communication

RECORD OF COTYLOPHORON COTYLOPHORUM FROM NECROPSY OF CAPTIVE SPOTTED DEAR (AXIS AXIS)

^aNayak, T., ^bPanda, M.R., ^bMohanty, B.N., ^bDehuri, M. and ^aSahu, T. ^aVAS, FARD, ODISHA

^bDepartment of Veterinary Parasitology, College of Veterinary Science & Animal Husbandry, O.U.A.T., Odisha, India. *Corresponding author email - manaswini2003@yahoo.com

ABSTRACT

Parasitic diseases represent a major concern in captive wild animals due to maintenance of animals in confined areas. Spotted deer (*Axis axis*) is a wild herbivore widely found in various parks and zoos of the country. The study was conducted to identify the gastro-intestinal parasites in spotted deer through necropsy examination in zoo and parks near Bhubaneswar. Out of the six deer examined, four spotted deer showed the presence of amphistomes, which were morphologically identified as *Cotylophoron cotylophorum*.

KEY WORDS: necropsy, spotted deer, amphistomes.

INTRODUCTION:

In zoos and zoological parks, amongst all herbivores, the Axis axis or spotted deer is the most beautiful and abundant cervid species in India (Arora, 1982). Captivity of wildlife creates an unnatural system and disrupts the balance between parasites and host creating a stressful environment due to which animal becomes diseased and can even die from parasitic loads, which they would have survived under natural conditions (Vanwyk and Boomkar, 2011). A wide range of parasitic species have been recorded in zoo animals. These parasites not only affect the animal health adversely but sometimes cause mortality, morbidity or even both (Borghare, 2009). The study was designed to record the endoparasitic infection of captive spotted deer by post mortem examination directly as the faecal egg larva counts always do not give a reliable indication of worm burden of the animal.

MATERIALS & METHODS

Necropsy examination of six no of spotted deer reared at Nandankanan Zoological Park, Rajbhawan Deer Park in Bhubaneswar and Tulsipur deer park ,Cuttack that died during the period from October 2016 to May 2017 was conducted to access the parasitic burden. During post mortem examination, efforts were made to collect the adult parasite alive for identification. The worms recovered were killed immediately putting in 70% alcohol and preserved in suitable preservative (10% formalin). The recovered adult

parasites from ruminal wall (Figure 1) were subjected to preservation, washing, staining, dehydration, clearing and fixation for studying the morphological characteristics of the parasites (Soulsby, 1982).

RESULTS & DISCUSSION

Out of the six spotted deer examined by necropsy, four revealed presence of amphistomes from the ruminal wall (Figure 2). On studying the morphological features, the parasite was identified as species of amphistome, Cotylophoron cotylophorum (Figure 3). No cestode or nematode or coccidian parasite were recovered from postmortem of spotted deer during the study period. The findings in the study was in conformity with the findings of Mukhopadhay, 2003 who had also reported the presence of Cotylophoron cotylophorum species of amphistomes in spotted deer from post mortem examination in West Bengal. The prevalence of Cotylophorun sp in axis axis deer in those who apparently looked healthy and active without any visible clinical signs of infection suggested that infections routinely are subclinical. Other species of amphistome Paramphistomum cervi has been recorded in National Park, Tadoba, Chandrapur, Maharashtra (Arora et al., 1985). Hafeez (1983) have reported occurrence of amphistomosis from the reticulum of spotted deer while Padhi et al. (1987) noted on the occurrence of amphistomosis in the rumen of spotted deer at the Nandankanan Biological Park, Odisha.



FIGURE 1, 2: Recovery of fluke from postmortem examination

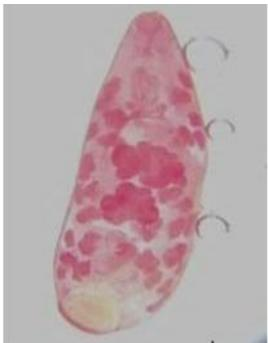

FIGURE 3: Stained specimen of Cotylophorun cotylophorum

CONCLUSION

This study also suggested a long term epidemiological survey of helminthic parasitic infection is highly essential for a better understanding of parasitism in detail to ensure better management and to find out the best possible ways to prevent the possible reoccurrence of existing infection in spotted deer in zoos and park.

ACKNOWLEGEMENTS

The authors are thankful to Dr. S. Panda, Diector, Nandankanan Zoological Park, Dr. A.K. Das, Senior Veterinary Officer, Dr. D. Mahapatra, Specialist and Dr. S.K. Sahu, VAS, Nandankanan Zoo for providing all facilities to conduct the research.

REFERENCES

Arora, B.M. (1982) Bibliography on microbiological, pathological, parasitological and Clinical Studies in Indian wild fauna-mammals, Aves and Reptiles. Division of Epidemiology. *Indian Veterinary Research Institute, Izatnagar, India.* 236.

Arora, B.M. (2003) Indian wildlife diseases and disorders, Association of Indian zoo and wildlife veterinarians, Bareilly.

Borghare, A.T., Badge, V.P. Jaulkar, A.D., Katre, D.D., Jumde, P.D., Maske, D.K. and Bhangale, G.N. (2009)

Incidence of gastro-intestinal helminthiasis in captive deer at Nagpur. *Veterinary World*, 2(9),337-338.

Hafeez Md (1983) Occurrence of amphistomes from the retic-uluim of spotted deer, Indian J. Anim. Health, 22(1), 81.

Mukhopadhayay, S.K. (2003) Studies on prevalence and aetiopathological aspect of common diseases in spotted deer in West Bengal. Ph.D. thesis abstract, West Bengal University of Animal and Fishery Sciences.

Padhi, B.C., Mohanty, A.K., Misra, S.C., and Panda, D.N. (1987) Parasitic diseases in spotted deer. Indian vet. J.64, 893.

Soulsby, E.J.L. (1982) Helminths, Arthropods and Protozoa of Domesticated animals, Bailliere and Yindall, London.

Van Wyk, I.C. and Boomker, J. (2011) The prevalence of helminthes in some common antelopes, warthogs and a bushpig in the Limpopo province, South Africa. Parasites of South African Wildlife. XIX. *Onderstepoort Journal of Veterinary Research*, 78: 1-11.